The Pelvic Floor



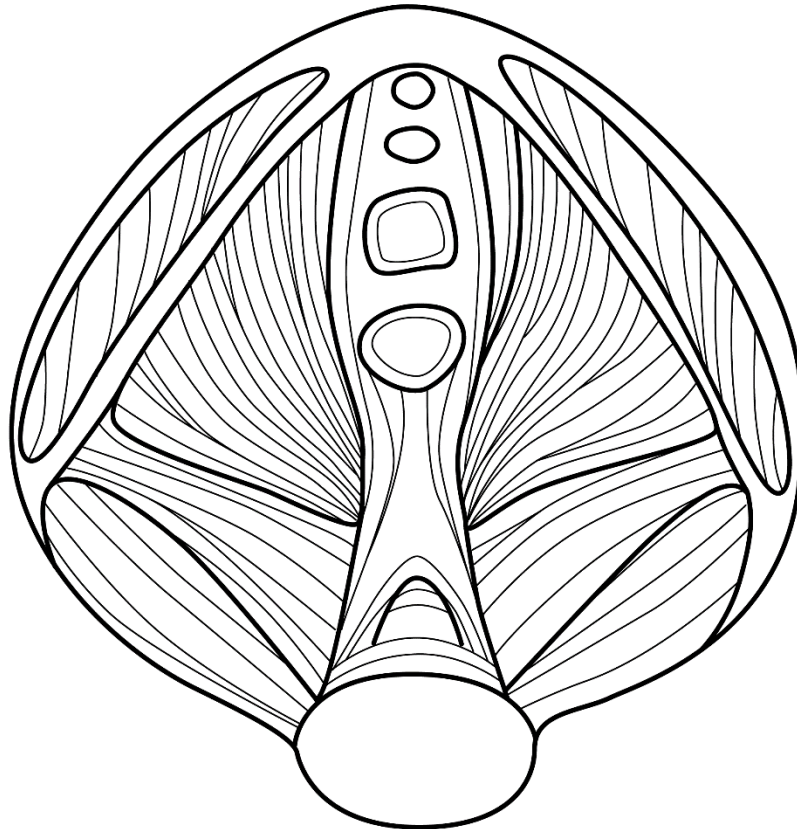

Label and colour the following structures of the pelvic floor. Thank you to *The Iconic* for providing this free colouring PDF.

pubic Symphysis
 obturator Internus
 dorsal vein of the clitoris
 Urethra
 vagina
 rectum
 levator Ani
 pubococcygeus

iliococcygeus
 puborectalis
 ischial spine
 coccygeus
 piriformis
 sacral promontory
 sacrococcygeal ligament
 coccyx